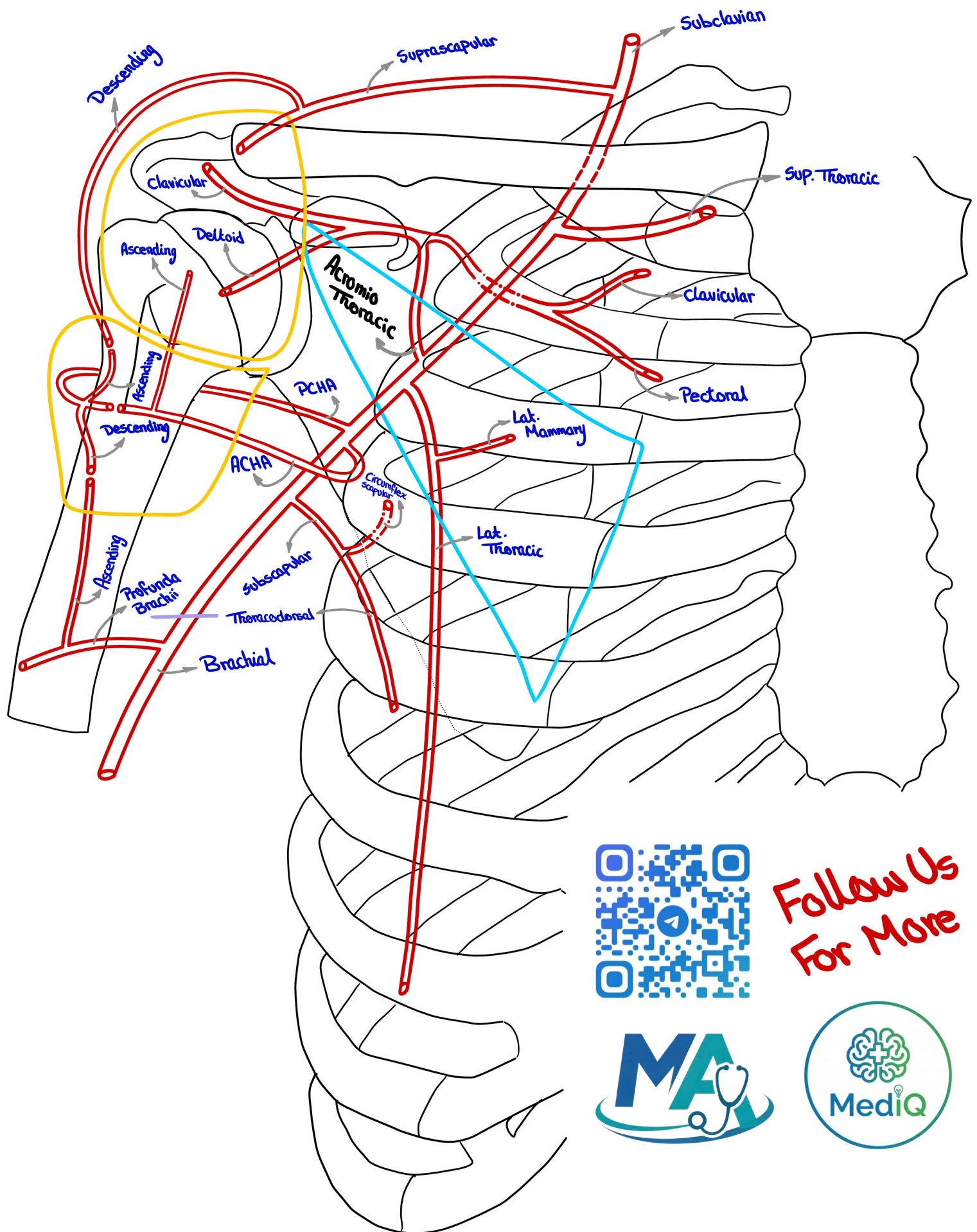
Follow Us
For More





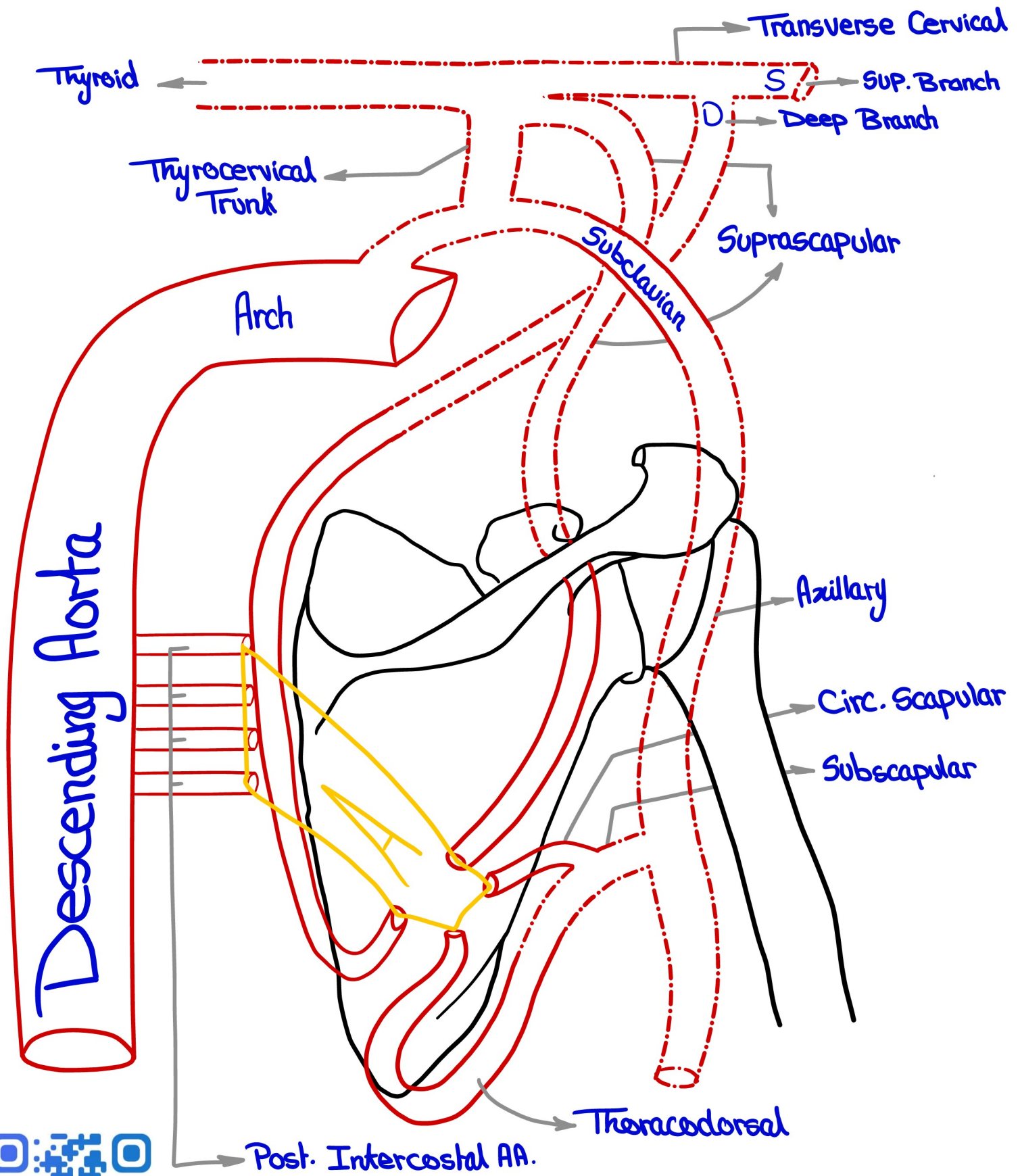

Brachial Artery

Behind Medial epicondyle

Behind lateral epicondyle

Front Medial epicondyle

Front lateral epicondyle

- Behind Medial epicondyle
 - sup. ulnar collateral
 - pos. of inf. ulnar collateral
 - pos. ulnar recurrent
- Behind lateral epicondyle
 - middle collateral
 - pos. interosseous recurrent of pos. interosseous artery
- Front Medial epicondyle
 - Ant. of inf. ulnar collateral
 - Ant. ulnar recurrent
- Front lateral epicondyle
 - Radial collateral
 - Radial recurrent





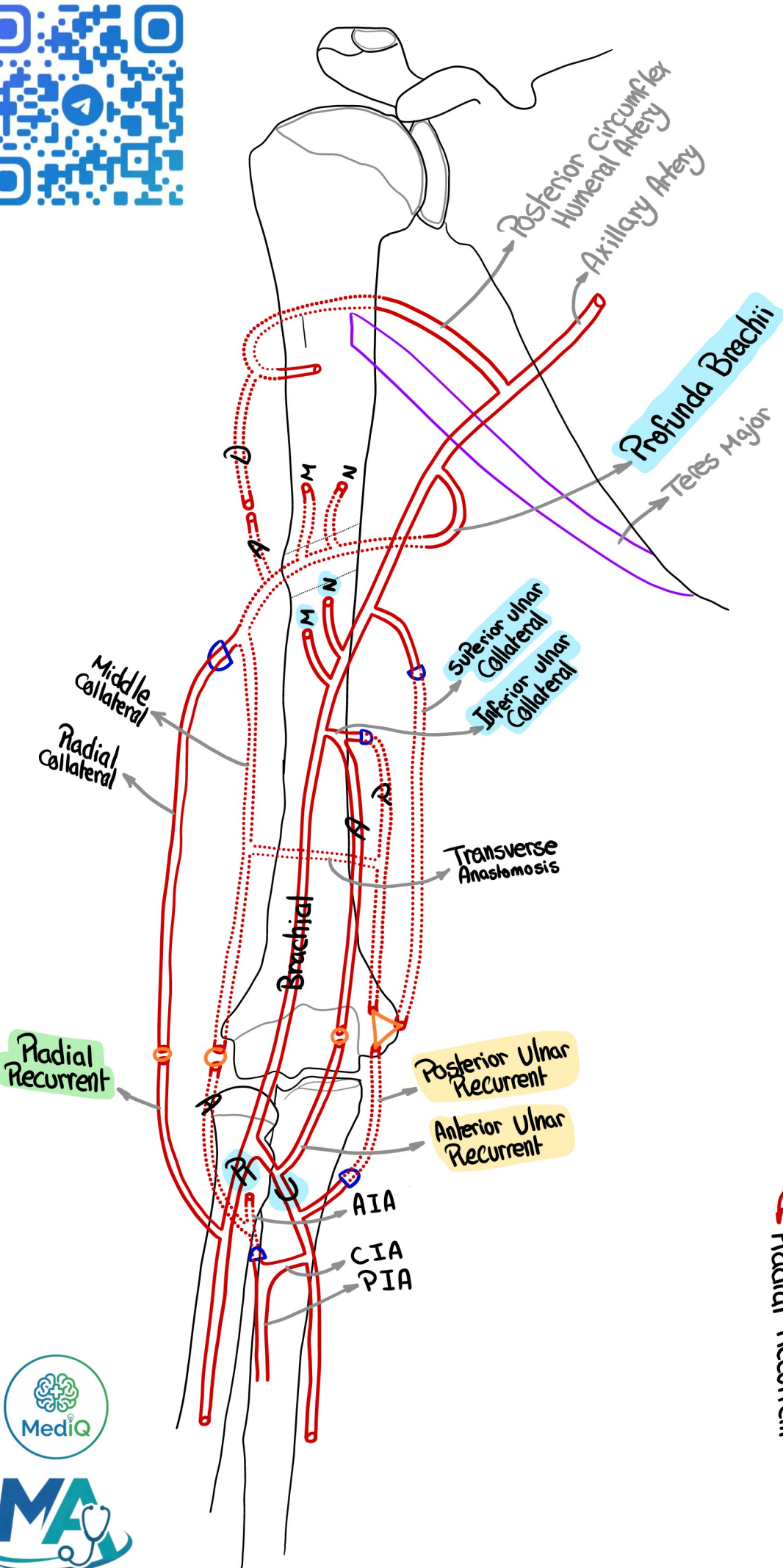

RP

Muscular

Ant. CarPal

Superficial Branch

Nutrient Muscular

Descending

Post. CarPal

PIRA

Median

CIA

Muscular

Ant. CarPal

Post. CarPal

Deep branch

Superficial Palmar

PURA
AURA

Brachio Radialis

F.C.R.

Radial N.

Ulnar N.

